



**PATIENT PRESENTING CLINICAL SIGNS**

Coco Creiglow History: One week of lethargy, anorexia and vomiting.

**SPECIES** Physical Examination: N/A.

Feline Urinalysis: N/A.

CBC: N/A.

**BREED** Serum Biochemistry: Elevated amylase and BUN.

DSH Radiographic Findings: N/A.

**SEX ULTRASONOGRAPHIC EXAMINATION OF THE ABDOMEN**

FS **Urinary System**

**AGE** Full urinary bladder with a normal appearance and thickness of the wall. Moderate amount of floating hyperechogenic sediment. No uroliths evident.

12 years

**WEIGHT** Normal trigone area, proximal urethra, and iliac blood vessels.

9 # Normal iliac lymph nodes. Ureters not visualized.

**INTERPRETED BY** Normal renal size with increased echogenic appearance, some loss of cortico-medullary differentiation, normal pelvis, and an irregular capsule.

Remo Lobetti, BVSc,  
MMedVet (Med), PhD,  
Dipl. ECVIM

**Adrenal Glands**

Normal shape, echogenic appearance, size, and position.

**IMAGING PERFORMED BY** **Spleen**

Dr Ukachi Ugorji, DVM

Normal size and echogenic appearance. Smooth homogenous parenchyma, smooth curvi-linear capsule, and normal vasculature. No evidence of inflammatory, neoplastic, infarction, or infiltrative changes noted.

**HOSPITAL NAME** **Liver**

Craig Road Animal  
Hospital

Normal size, echogenic appearance, portal markings, and regular curvilinear capsule. No nodules or masses evident. Full gall bladder containing small amount of hyperechogenic sediment. Normal appearance and thickness of the gall bladder wall. Normal bile duct.

**REFERRING VET** **Gastrointestinal**

Dr Solitaire Goldfied

**INVOICE** Normal appearance of the stomach, duodenum, small intestine, ileo-cecal junction, and colon with no loss of layering, normal wall thickness and peristaltic activity, and no distension of the lumen.

303164 **Pancreas**

**DATE** Normal size and echogenic appearance. Normal echogenic appearance of the mesentery and fat surrounding the pancreas.

8/4/22



**PATIENT** *Free Abdomen*

Coco Creiglow  
Normal mesenteric lymph nodes.  
No ascites.

**SPECIES**

Feline

**BREED**

DSH

**SEX**

FS

**AGE**

12 years

**WEIGHT**

9 #

**INTERPRETED BY**

Remo Lobetti, BVSc,  
MMedVet (Med), PhD,  
Dipl. ECVIM

**ULTRASONOGRAPHIC FINDINGS**

Primary Findings:

- Renal disease.
- Urinary bladder sediment.

Secondary Findings:

- Gall bladder sediment.

**INTERPRETATION OF THE FINDINGS & FURTHER RECOMMENDATIONS**

The appearance of the kidneys is consistent with chronic kidney disease, with bacterial nephritis and hypertensive nephropathy differential diagnoses.

Etiologies for the urinary bladder sediment would be bacterial cystitis, sterile cystitis, hemorrhage, crystalluria, and debris.

Further assessment would be urinalysis, urine culture, UPC, and blood pressure.

Specific therapy would be dependent on an etiological diagnosis. Initial management of the renal disease would be renal diet, enteric phosphate binders as needed, and an ACE inhibitor/receptor blocker.

**IMAGING PERFORMED BY**

Dr Ukachi Ugorji, DVM

**HOSPITAL NAME**

Craig Road Animal  
Hospital

**REFERRING VET**

Dr Solitaire Goldfied

**INVOICE**

303164

**DATE**

8/4/22



**PATIENT**

Coco Creiglow

**SPECIES**

Feline

**BREED**

DSH

**SEX**

FS

**AGE**

12 years

**WEIGHT**

9 #

**IMAGES**

**Urinary bladder**



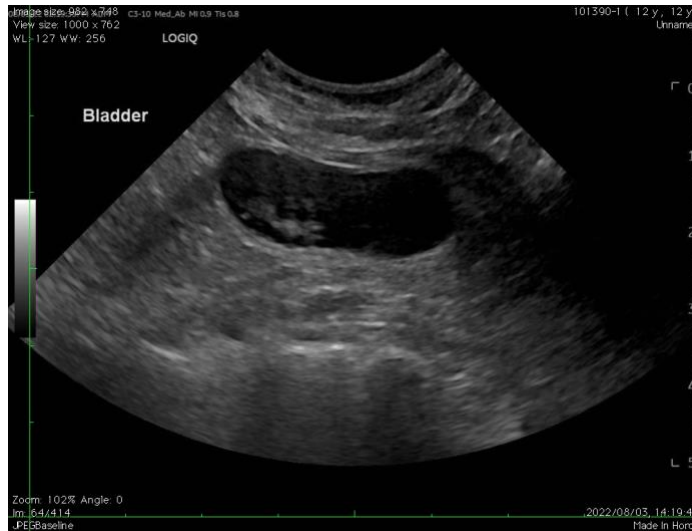

**Left kidney**



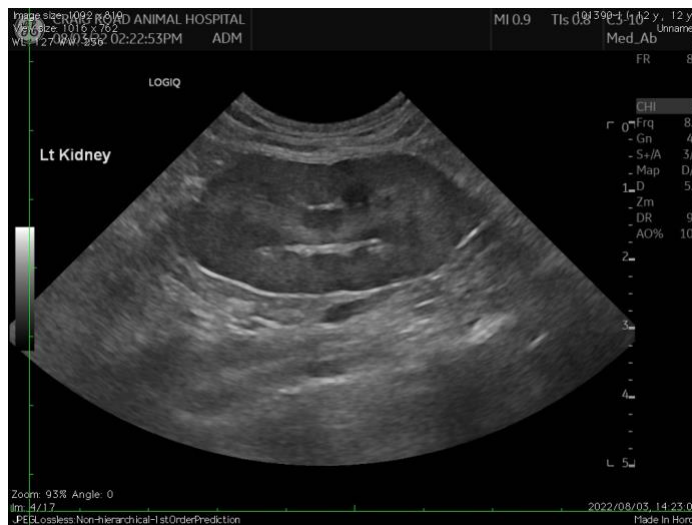

**INTERPRETED BY**

Remo Lobetti, BVSc,  
MMedVet (Med), PhD,  
Dipl. ECVIM

**IMAGING PERFORMED BY**

Dr Ukachi Ugorji, DVM

**HOSPITAL NAME**

Craig Road Animal  
Hospital

**REFERRING VET**

Dr Solitaire Goldfied

The information and recommendations provided are based on the images presented by the referring veterinarian. No evaluation can be communicated regarding pathology that was not visible in the image/video clips provided.

Thank you for this referral. If the clinical or image interpretation does not parallel your findings or if I can be of any further assistance, please contact me.

**INVOICE**

303164

**DATE**

8/4/22

**Remo Lobetti, BVSc, MMedVet (Med), PhD, Dipl. ECVIM (Internal Medicine)**  
[rlobetti@mweb.co.za](mailto:rlobetti@mweb.co.za)